

Teat skin evaluation scores:

Score 1	Score 2	Score 3	Score 4
Teat skin is smooth , free from scales, cracks or chapping.	Teat skin shows some evidence of scaling .	Teat skin is chapped . Some small warts may be present.	Teat skin is chapped and cracked . Redness, indicating inflammation is present. Numerous warts may be present.
			

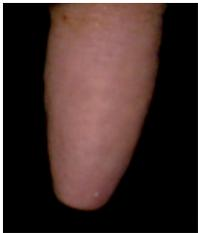

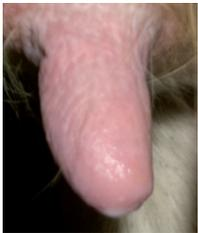

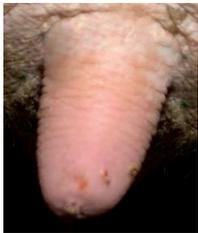

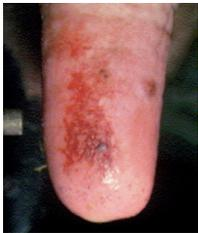

Teat end evaluation scores:

Score 1	Score 2	Score 3	Score 4
Teat end sphincter is smooth , with no evidence of irritation.	Teat end has a raised ring .	Teat end sphincter is roughened with slight cracks , but no redness is present.	Teat end sphincter is inverted with many cracks, giving a "flowered" appearance. Teat end may have old but healing scabs.
			